

Cancer Association of South Africa (CANSA)



Fact Sheet on Angioimmunoblastic T-Cell Lymphoma

Introduction

Lymphoma is a type of cancer involving cells of the immune system, called lymphocytes. Just as cancer represents many different diseases, lymphoma represents many different cancers of lymphocytes -- about 35 different subtypes, Lymphoma is a group of cancers that affect the cells that play a role in the immune system and primarily represents cells involved in the lymphatic system of the body.

[Picture Credit: Lymphatic System]

Types of Lymphoma

Lymphomas fall into one of two major categories:

- Hodgkin's lymphoma (HL, previously called Hodgkin's disease)
- Non-Hodgkin's Lymphoma (NHL, all other lymphomas)

These two types occur in the same places, may be associated with the same symptoms, and often have similar appearance on physical examination. However, they are readily distinguishable via microscopic examination.

Angioimmunoblastic T-Cell Lymphoma (AITL)

Angioimmunoblastic T-cell lymphoma (AITL) is a rare, aggressive (fast-growing) T-cell lymphoma that accounts for approximately one to two percent of all non-Hodgkin's Lymphoma cases. Elderly patients are more likely to have AITL, and it occurs more often in men than women. The majority of patients with AITL are diagnosed with advanced-stage disease.

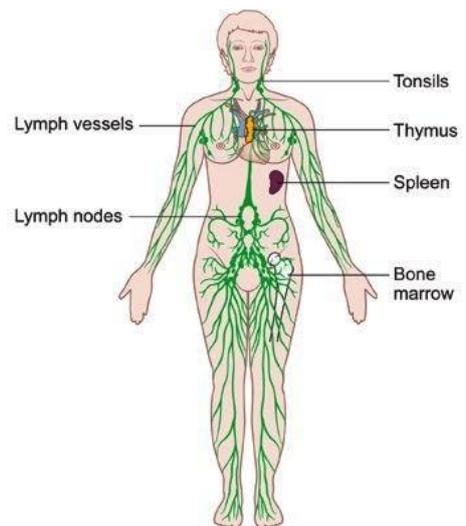

Diagram of the lymphatic system
Copyright © CancerHelp UK

Researched and Authored by Prof Michael C Herbst

[D Litt et Phil (Health Studies); D N Ed; M Art et Scien; B A Cur; Dip Occupational Health; Dip Genetic Counselling; Dip Audiometry and Noise Measurement; Diagnostic Radiographer; Medical Ethicist]

Approved by Ms Elize Joubert, Chief Executive Officer [BA Social Work (cum laude); MA Social Work]

April 2019

Moskowitz, A.J. 2019.

“Patients with angioimmunoblastic T-cell lymphoma (AITL), one of the most common types of peripheral T-cell lymphoma (PTCL), typically present with advanced disease, systemic symptoms, and immune deregulation. Treatment can be challenging owing to frequent relapses after initial and subsequent therapy.”

Yabe, M., Dogan, A., Horwitz, S.M. & Moskowitz, A.J. 2019.

“Angioimmunoblastic T-cell lymphoma (AITL) is one of the most common types of T-cell lymphoma, representing about 15-20% of cases of peripheral T-cell lymphoma (PTCL). It is characterized by a unique clinical presentation and distinct pathologic and molecular features. Classes of drugs particularly active in AITL are emerging; however, treatment of relapsed and refractory disease remains a challenge. “

Incidence of Angioimmunoblastic T-Cell Lymphoma in South Africa (AITL)

The National Cancer Registry (2014) does not provide information regarding the incidence of Angioimmunoblastic T-Cell Lymphoma.

Causes of Angioimmunoblastic T-Cell Lymphoma (AITL)

It has been noticed that many people with this lymphoma show signs of having had an infection with a virus called the Epstein–Barr virus (EBV). It is not clear, however, whether this virus is causing the genetic changes in the lymphocytes – which then grow out of control to form a lymphoma – or whether an EBV infection has just been reawakened in the body because the immune system is not working as well as it should because of the lymphoma.

Signs and Symptoms of Angioimmunoblastic T-Cell Lymphoma (AITL)

Angioimmunoblastic T-Cell Lymphoma (AITL) causes a wide range of possible symptoms:

- Lumps, which are swollen lymph nodes (glands) found in the groin, armpits and neck
- Feeling generally unwell
- Unexplained fever
- Weight loss without trying to lose weight
- Night sweats
- Itching
- Lymph nodes that are abnormal in size, number or consistency
- Oedema
- Abdominal discomfort and sometimes distension (swelling) caused by cancerous lymphocytes in the spleen and/or the liver or by a collection of fluid in the abdomen (this is called 'ascites')
- Difficulty with breathing due to collection of fluid around the lungs (a pleural effusion)

- Maculopapular rashes (these can resemble a viral rash)

[Picture Credit:
Typical Rash Associated with AITL]



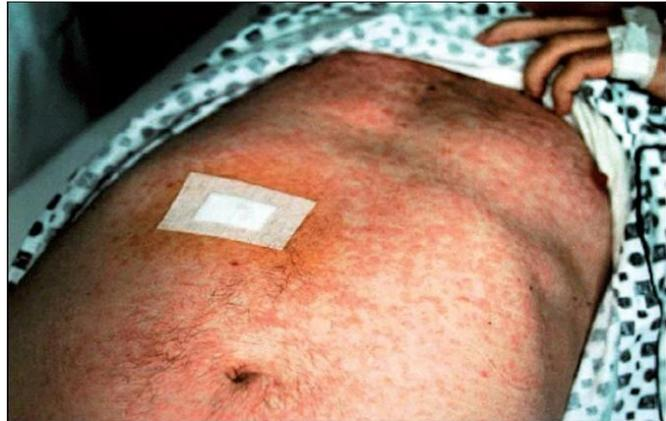

- Joint pains
- Tiredness or shortness of breath due to a type of anaemia called 'haemolytic anaemia', which is caused by an autoimmune reaction against red blood cells
- Symptoms of infections – infections are more likely to occur and to be more severe if there is AITL in the bone marrow.

Diagnosis of Angioimmunoblastic T-Cell Lymphoma (AITL)

The patient will have a physical examination and may have some or all of the following tests:

- blood tests – to measure the numbers of different blood cells in the sample (the blood counts)
- bone marrow biopsy, a test in which a small sample is taken from the bone marrow in the hip bone to see if the lymphoma is affecting the bone marrow
- scans – computed tomography (a CT scan) of the chest, abdomen and
- positron-emission tomography (a PET scan)

Ellis, C., Ramirez, J. & LaFond, A.A. 2018.

“Angioimmunoblastic T-cell lymphoma (AITL) is an aggressive form of peripheral T-cell lymphoma that is characterized by lymphadenopathy, night sweats, fever, weight loss, and autoimmune phenomena. Cutaneous manifestations are present in up to 50% of cases, but few cases are reported in the dermatologic literature. We present a case of AITL that manifested in the skin. The patient was diagnosed with diffuse large B-cell non-Hodgkin lymphoma 3 months prior based on results from a lymph node biopsy. Reexamination and immunohistochemical staining of the previously biopsied lymph node specimen revealed the same clonal population of T cells positive for CD3, CD4, CD10, and programmed cell death protein 1 (PD-1) that was present in the skin and confirmed a diagnosis of AITL. Angioimmunoblastic T-cell lymphoma is frequently misdiagnosed due to its nonspecific clinical and histologic findings; it is not uncommon for AITL to be mistaken for other types of lymphoma. Dermatologists and dermatopathologists can play an important role in the recognition of this difficult-to-diagnose malignancy.”

Szablewski V, Dereure O, René C, Tempier A, Durand L, Alame M, Cacheux V, Costes-Martineau V. 2019.

BACKGROUND: We report the cases of three patients presenting skin lesions whose biopsies showed nodular polymorphic infiltrates consisting of lymphocytes, plasma cells, histiocytes, eosinophils, B blasts, and Hodgkin Reed-Sternberg (HRS)-like cells. Two of them were initially diagnosed as classical Hodgkin lymphoma (cHL), on the other hand, the last one as a B-cell lymphoma. All patients have been treated for angioimmunoblastic T-cell lymphoma (AITL).

Researched and Authored by Prof Michael C Herbst

[D Litt et Phil (Health Studies); D N Ed; M Art et Scien; B A Cur; Dip Occupational Health; Dip Genetic Counselling; Dip Audiometry and Noise Measurement; Diagnostic Radiographer; Medical Ethicist]

Approved by Ms Elize Joubert, Chief Executive Officer [BA Social Work (cum laude); MA Social Work]

April 2019

METHODS: We performed a second review of the skin biopsies with further immunophenotypic molecular analyses. Scrupulous observation revealed, in the background of the three cases, atypical small to medium-sized lymphocytes carrying a CD3+, CD4+ T-cell phenotype and expressing PD1 and CXCL13 follicular helper T-cell markers. The two lesions initially diagnosed as cHL showed scattered HRS-like cells with CD30+, CD15+, PAX5+, CD20-, Epstein Barr Virus (EBV) + classical phenotype. The case initially diagnosed as B-cell lymphoma showed a diffuse B-cell proliferation associated with small B-cell and medium to large-sized B blasts that were positive for EBV.

CONCLUSION: Those cases highlighted that atypical T-cells may be obscured by B-cell proliferation mimicking cHL or B-cell lymphoma in cutaneous localization of AITL and confirmed the requirement of collecting clinical information before performing a diagnosis.

Staging of Angioimmunoblastic T-Cell Lymphoma (AITL)

Once the test results of all the tests are back the medical team will be able to tell what stage the lymphoma is at.

Treatment of Angioimmunoblastic T-Cell Lymphoma (AITL)

A few people can be treated with steroid tablets alone, but Angioimmunoblastic T-Cell Lymphoma (AITL) is usually treated with:

- Chemotherapy - chemotherapy is treatment with drugs that kill the lymphoma cells or stop them from dividing.
- Stem cell transplantation

Epperla, N., Ahn, K.W., Litovich, C., Ahmed, S., Battiwalla, M., Cohen, J.B., Dahi, P., Farhadfar, N., Farooq, U., Freytes, C.O., Ghosh, N., Haverkos, B., Herrera, A., Hertzberg, M., Hildebrandt, G., Inwards, D., Kharfan-Dabaja, M.A., Khimani, F., Lazarus, H., Lazaryan, A., Lekakis, L., Murthy, H., Nathan, S., Nishihori, T., Pawarode, A., Prestidge, T., Ramakrishnan, P., Rezvani, A.R., Romee, R., Shah, N.N., Sureda, A., Fenske, T.S. & Hamadani, M. 2019.

BACKGROUND: There is a paucity of data on the role of allogeneic hematopoietic cell transplantation (allo-HCT) in patients with angioimmunoblastic T-cell lymphoma (AITL). Using the CIBMTR registry, we report here the outcomes of AITL patients undergoing an allo-HCT.

METHODS: We evaluated 249 adult AITL patients who received their first allo-HCT during 2000-2016.

RESULTS: The median patient age was 56 years (range = 21-77). Majority of the patients were Caucasians (86%), with a male predominance (60%). Graft-versus-host disease (GVHD) prophylaxis was predominantly calcineurin inhibitor-based approaches while the most common graft source was peripheral blood (97%). Median follow-up of survivors was 49 months (range = 4-170 months). The cumulative incidence of grade 2-4 and grade 3-4 acute GVHD at day 180 were 36% (95% CI = 30-42) and 12 (95% CI = 8-17), respectively. The cumulative incidence of chronic GVHD at 1 year was 49% (95%CI 43-56). The 1-year non-relapse mortality (NRM) was 19% (95% CI = 14-24), while the 4-year relapse/progression, progression-free survival (PFS), and overall survival (OS) were 21% (95% CI = 16-27), 49% (95% CI = 42-56), and 56% (95% CI = 49-63), respectively. On multivariate analysis, chemoresistant status at the time of allo-HCT was associated with a significantly higher risk for therapy failure (inverse of PFS)

(RR = 1.73 95% CI = 1.08-2.77), while KPS < 90% was associated with a significantly higher risk of mortality (inverse of OS) (RR = 3.46 95% CI = 1.75-6.87).

CONCLUSION: Our analysis shows that allo-HCT provides durable disease control even in AITL patients who failed a prior auto-HCT and in those subjects with refractory disease at the time of allografting.

- Supportive Treatments:
- Supportive treatments are treatments the patient is given to help with the symptoms of the lymphoma and the side effects of the chemotherapy.

Moskowitz, A.J. 2019.

“Patients with angioimmunoblastic T-cell lymphoma (AITL), one of the most common types of peripheral T-cell lymphoma (PTCL), typically present with advanced disease, systemic symptoms, and immune deregulation. Treatment can be challenging owing to frequent relapses after initial and subsequent therapy. The front-line treatment approach currently mirrors the approach used for other nodal PTCLs with cyclophosphamide, doxorubicin, vincristine, and prednisone chemotherapy and consideration for autologous stem-cell transplant (SCT). In the relapsed and refractory settings, allogeneic SCT offers the chance for long-term remission. Choice of treatment of relapsed or refractory disease depends on whether an allogeneic SCT is planned. Agents with preferential activity in relapsed or refractory AITL include epigenetic modifiers such as histone deacetylase inhibitors and hypomethylating agents. Other targeted agents show promise in AITL, including brentuximab vedotin and phosphoinositide-3-kinase inhibitors. Ongoing studies are evaluating new potential targets for AITL, with particular focus on identifying markers of response and resistance. Additional studies are assessing incorporation of novel agents into the front-line treatment of AITL. These studies will lead to more individualized treatment approaches and, ultimately, improved outcomes for patients with AITL.”

Follow-up Care and Support

Once treatment is completed and AITL is in remission, physicians will continue to monitor the health and status of each patient. Patients in remission should have regular visits (at least 6-monthly in the beginning) with their physician who is familiar with their medical history as well as with the treatments they have received.

Disease relapse and infections are common with this cancer. It is important to seek medical attention for fever or other symptoms related to improper functioning of the immune system.

About Clinical Trials

Clinical trials are research studies that involve people. They are conducted under controlled conditions. Only about 10% of all drugs started in human clinical trials become an approved drug.

Clinical trials include:

- Trials to test effectiveness of new treatments
- Trials to test new ways of using current treatments
- Tests new interventions that may lower the risk of developing certain types of cancers
- Tests to find new ways of screening for cancer

The South African National Clinical Trials Register provides the public with updated information on clinical trials on human participants being conducted in South Africa. The Register provides information on the purpose of the clinical trial; who can participate, where the trial is located, and contact details.

For additional information, please visit: www.sanctr.gov.za/

Medical Disclaimer

This Fact Sheet is intended to provide general information only and, as such, should not be considered as a substitute for advice, medically or otherwise, covering any specific situation. Users should seek appropriate advice before taking or refraining from taking any action in reliance on any information contained in this Fact Sheet. So far as permissible by law, the Cancer Association of South Africa (CANSA) does not accept any liability to any person (or his/her dependants/estate/heirs) relating to the use of any information contained in this Fact Sheet.

Whilst CANSA has taken every precaution in compiling this Fact Sheet, neither it, nor any contributor(s) to this Fact Sheet can be held responsible for any action (or the lack thereof) taken by any person or organisation wherever they shall be based, as a result, direct or otherwise, of information contained in, or accessed through, this Fact Sheet.



Sources and References Consulted or Utilised

American Cancer Society

<http://www.cancer.org/Cancer/Non-HodgkinLymphoma/DetailedGuide/non-hodgkin-lymphoma-risk-factors>

Armitage, J.O. 2017. The aggressive peripheral T-cell lymphomas: 2017. *Am J Hematol.* 2017 Jul;92(7):706-715. doi: 10.1002/ajh.24791. Review. PMID: 28516671.

Autologous Transplant

<http://multiple-sclerosis-research.blogspot.com/p/grand-challenges-in-ms.html>

Boston Children's Hospital

<http://childrenshospital.org/az/Site2182/mainpageS2182P1.html>

Cancer Research UK

<http://www.cancerresearchuk.org/cancer-info/cancerstats/types/hodgkinslymphoma/riskfactors/hodgkins-lymphoma-risk-factors#genetics>

Cells of the Immune System

http://www.alohamedicinals.com/how-your-immune-system-works.html#.VBvpG_mSySo

Ellis, C., Ramirez, J. & LaFond, A.A. 2018. Angioimmunoblastic T-cell Lymphoma mimicking diffuse large B-cell Lymphoma. *Cutis.* 2018 Sep;102(3):179-182.

eMedicineHealth. Lymphoma. http://www.emedicinehealth.com/lymphoma/article_em.htm

Researched and Authored by Prof Michael C Herbst

[D Litt et Phil (Health Studies); D N Ed; M Art et Scien; B A Cur; Dip Occupational Health; Dip Genetic Counselling; Dip Audiometry and Noise Measurement; Diagnostic Radiographer; Medical Ethicist]

Approved by Ms Elize Joubert, Chief Executive Officer [BA Social Work (cum laude); MA Social Work]

April 2019

Epperla, N., Ahn, K.W., Litovich, C., Ahmed, S., Battiwalla, M., Cohen, J.B., Dahi, P., Farhadfar, N., Farooq, U., Freytes, C.O., Ghosh, N., Haverkos, B., Herrera, A., Hertzberg, M., Hildebrandt, G., Inwards, D., Kharfan-Dabaja, M.A., Khimani, F., Lazarus, H., Lazaryan, A., Lekakis, L., Murthy, H., Nathan, S., Nishihori, T., Pawarode, A., Prestidge, T., Ramakrishnan, P., Rezvani, A.R., Romee, R., Shah, N.N., Sureda, A., Fenske, T.S. & Hamadani, M. 2019. Allogeneic hematopoietic cell transplantation provides effective salvage despite refractory disease or failed prior autologous transplant in angioimmunoblastic T-cell lymphoma: a CIBMTR analysis. *J Hematol Oncol.* 2019 Jan 10;12(1):6. doi: 10.1186/s13045-018-0696-z.

Fujisawa, M., Chiba, S. & Sakata-Yanagimoto, M. 2017. Recent progress in the understanding of angioimmunoblastic T-cell lymphoma. *J Clin Exp Hematop.* 2017;57(3):109-119. doi: 0.3960/jslrt.17019. PMID: 29279549.

Fukumoto K, Nguyen TB, Chiba S, Sakata-Yanagimoto M. 2017. Review of the biologic and clinical significance of genetic mutations in angioimmunoblastic T-cell lymphoma. *Cancer Sci.* 2017 Sep 10. doi: 10.1111/cas.13393. [Epub ahead of print] Review. PMID: 28889481.

Hodgkin's Lymphoma

https://www.google.co.za/search?q=hodgkin%27s+lymphoma&source=lnms&tbn=isch&sa=X&ei=Kl-ZU_bUJaeV7Ab_q4CwCA&sqi=2&ved=0CAYQ_AUoAQ&biw=1517&bih=714&dpr=0.9#facrc=_&imgdii=wrUKxr_raB8ehM%3A%3B3MTF6fAZjSVIEM%3BwrUKxr_raB8ehM%3A&imgcr=wrUKxr_raB8ehM%253A%3BByWB-1qzXMW4rDM%3Bhttp%253A%252F%252Fs2.hubimg.com%252Fu%252F6438913_f260.jpg%3Bhttp%253A%252F%252Fki.mhdimino.blogspot.com%252F2013%252F03%252Fhodgkins-disease-overview.html%3B260%3B195

Lee, T., Park, B.G., You, E., Cho, Y.U., Jang, S., Lee, S.M., Suh, C. & Park, C.J. 2018. Bone marrow involvement of Epstein-Barr virus-positive large B-cell lymphoma in a patient with angioimmunoblastic T-cell lymphoma. *Ann Lab Med.* 2018 Mar;38(2):172-175. doi: 10.3343/alm.2018.38.2.172. PMID: 29214764.

Lemonnier F, Mak TW. 2017. Angioimmunoblastic T-cell lymphoma: more than a disease of T follicular helper cells. *J Pathol.* 2017 Aug;242(4):387-390. doi: 10.1002/path.4920. Epub 2017 Jun 29. PMID: 28543514.

Lymphatic System

http://www.google.co.za/imgres?start=83&hl=en&sa=X&rlz=1T4LENN_enZA490ZA490&biw=1366&bih=613&tbn=isch&prmd=imvns&tbnid=-flgwTmsqqhLNM:&imgrefurl=http://cancerhelp.cancerresearchuk.org/type/hodgkins-lymphoma/about/what-is-hodgkins-lymphoma&docid=sUkIP6oPMYlj-M&imgurl=http://cancerhelp.cancerresearchuk.org/prod_consump/groups/cr_common/%2540cah/%2540gen/documents/image/crukimg_1000img-12066.jpg&w=350&h=431&ei=YdRSUOCpMOSx0QXWr4DABQ&zoom=1&iact=hc&vpx=1106&vpy=249&dur=2671&hovh=249&hovw=202&tx=127&ty=114&sig=107310304455409594391&page=4&tbnh=129&tbnw=105&ndsp=30&ved=1t:429,r:29,s:83,i:96

Lymphoma Association UK

<http://www.lymphomas.org.uk/sites/default/files/pdfs/Angioimmunoblastic-T-cell-lymphoma.pdf>

Lymphomainfo.net

<http://www.lymphomainfo.net/nhl/classify.html>

<http://www.lymphomainfo.net/nhl/types/t-ail.html>

Lymphoma Research Foundation

<http://www.lymphoma.org/site/pp.asp?c=bkLTKaOQLmK8E&b=6300145>

MacMillan Cancer support

<http://www.macmillan.org.uk/Cancerinformation/Cancertypes/Lymphomanon-Hodgkin/TypesofNHL/Burkitt.aspx>

Medscape

<http://emedicine.medscape.com/article/1099386-overview#aw2aab6b4>

Merseyside & Cheshire Cancer Network

<http://www.mccn.nhs.uk/userfiles/documents/Guidelines%20for%20treatment%20of%20Burkitts%20Lymphoma%20DEC%202010.pdf>

Mayo Clinic

<http://www.mayoclinic.com/health/hodgkins-disease/DS00186/DSECTION=risk-factors>

Researched and Authored by Prof Michael C Herbst

[D Litt et Phil (Health Studies); D N Ed; M Art et Scien; B A Cur; Dip Occupational Health; Dip Genetic Counselling; Dip Audiometry and Noise Measurement; Diagnostic Radiographer; Medical Ethicist]

Approved by Ms Elize Joubert, Chief Executive Officer [BA Social Work (cum laude); MA Social Work]

April 2019

Medline Plus

<http://www.nlm.nih.gov/medlineplus/ency/article/001308.htm>

Moskowitz, A.J. 2019. Practical treatment approach for Angioimmunoblastic T-cell lymphoma. *J Oncol Pract.* 2019 Mar;15(3):137-143. doi: 10.1200/JOP.18.00511.

National Cancer Institute

<http://www.training.seer.cancer.gov/lymphoma/abstract-code-stage/>
<http://www.cancer.gov/clinicaltrials/learningabout/what-are-clinical-trials>

Rodriguez-Justo, M., Attygalle, A.D., Munson, P., Roncador, G, Maragioti, T. & Pirisw, M.A. 2009. Antioimmunoblastic T-Cell lymphoma with hyperplastic germinal centres: a neoplasia with origin in the outer zone of the germinal centre? Clinicopathological and immunohistochemical study of 10 cases with follicular T-cell markers. *Modern Pathology*, 22:753-761. doi:10.1038/modpathol.2009.12; published online 27 March 2009

Szablewski V, Dereure O, René C, Tempier A, Durand L, Alame M, Cacheux V, Costes-Martineau V. 2019. Cutaneous localization of angioimmunoblastic T-cell lymphoma may masquerade as B-cell lymphoma or classical Hodgkin lymphoma: A histologic diagnostic pitfall. *J Cutan Pathol.* 2019 Feb;46(2):102-110. doi: 10.1111/cup.13382. Epub 2018 Dec 10.

The Burkitt's Lymphoma Society

<http://burkittslymphomasociety.com/>

University of Maryland Medical Center

http://www.umm.edu/patiented/articles/what_risk_factors_non-hodgkins_lymphomas_000084_2.htm

WebMD

<http://www.webmd.com/cancer/burkitt-lymphoma-prognosis-diagnosis-treatments>

Yabe, M., Dogan, A., Horwitz, S.M. & Moskowitz, A.J. 2019. Angioimmunoblastic T-cell Lymphoma. *Cancer Treat Res.* 2019;176:99-126. doi: 10.1007/978-3-319-99716-2_5.